



Case presentation

Wunderlich syndrome associated with warfarin use

S ndrome de Wunderlich asociado al uso de Warfarina

Eilen Carol Reyes Gri ñán ^{1*} <u>https://orcid.org/0000-0003-4428-4757</u> Gabriela Hern ández Sanchez ¹ <u>https://orcid.org/0009-0001-3042-3317</u> Miriam Daymi Hern ández Rech ¹ <u>https://orcid.org/0009-0006-8468-0024</u> Sigfredo Calzadilla Feijoo ¹ <u>https://orcid.org/0009-0004-8931-6243</u> Jos é Antonio Jordan Gonz ález ¹ <u>https://orcid.org/0000-0001-5438-7229</u> Luis Enrique Concepci ón Portales ¹ <u>https://orcid.org/0000-0002-4348-5963</u>

¹ Medical-Surgical Research Center. Havana, Cuba. *Corresponding author. Email: <u>eilenrg99@gmail.com</u>

SUMMARY

Introduction: Wunderlich syndrome is described as spontaneous or non-traumatic renal hemorrhage. It is a rare and frequently fatal condition.

Objective: To present a case of Wunderlich syndrome associated with the use of oral anticoagulants.

Clinical case: A 77-year-old male patient with a personal history of hypertension, ischemic heart disease and atrial fibrillation treated with warfarin, without adequate control. He comes to the emergency room with a colicky right lumbar pain that has lasted two days and has radiated to the right flank, iliac fossa and hemiscrotum, associated with hematuria, sweating and chills, with no fever, and marked weakness and general malaise. He denies any history of trauma or other urinary symptoms. Signs of hypovolemia associated with the pain are present.

Complementary tests were indicated, where a retroperitoneal hematoma was found in relation to Wunderlich syndrome. A

http://revcimeq.sld.cu/index.php/imq revinmedquir@infomed.sld.cu





conservative approach was maintained and, as the general condition deteriorated, it was decided to perform emergency surgical treatment, where, when approaching the retroperitoneum area, a perirenal hematoma was found in relation to the lower pole of the right kidney. Right nephrectomy was performed. The histological study did not define an anatomical cause. **Conclusions:** Wunderlich syndrome is a rare condition, but can be fatal if not treated promptly. Treatment depends on the patient's hemodynamic status.

Keywords: oral anticoagulant; nephrectomy; hematuria.

RESUMEN

Introducción: El S ndrome de Wunderlich se describe como la hemorragia renal espontánea o de origen no traumático. Es una entidad poco frecuente y con frecuencia mortal.

Objetivo: Presentar un caso de s ndrome de Wunderlich asociado al uso de anticoagulantes orales.

Caso cl ńico: Paciente masculino de 77 a ños de edad, con antecedentes patológicos personales de hipertensión arterial, cardiopat á isqu émica y fibrilación auricular tratada con warfarina, sin control adecuado. Acude a cuerpo de guardia por presentar dolor lumbar derecho a tipo cólico, de dos d ás de evolución con irradiación a flanco, fosa iliaca y hemiescroto derechos, asociado a hematuria, sudoraciones y escalofrós, sin constatar fiebre, y marcado decaimiento y malestar general. Niega antecedente de trauma y otros s íntomas urinarios. Se constatan signos de hipovolemia asociado al dolor.

Se indican complementarios donde se constata hematoma retroperitoneal en relación con un s índrome de Wunderlich. Se mantuvo una conducta conservadora y al presentar deterioro del estado general se decide realizar tratamiento quirúrgico de urgencia donde, al abordar la zona de retroperitoneo, se constató un hematoma perirrenal en relación con el polo inferior del riñón derecho. Se realizó nefrectom ía

http://revcimeq.sld.cu/index.php/imq revinmedquir@infomed.sld.cu





derecha. En el estudio histológico no se definió causa anatómica.

Conclusiones: El s ndrome de Wunderlich es una entidad poco frecuente, pero puede ser mortal si no se trata de manera oportuna. El tratamiento depende del estado hemodin ámico del paciente.

Palabrasclave:anticoagulante oral;nefrectom ís;hematuria

Received: 08/15/2024 Accepted: 05/10/2024

INTRODUCTION

Spontaneous subcapsular or perirenal hemorrhage of non-traumatic etiology is a rare condition that causes a sudden collection of blood in the renal cell. Hemoperitoneum is exceptional. The hemorrhage is self-limited by the resistance of the perirenal tissue. ⁽¹⁾

Spontaneous retroperitoneal hemorrhage was subtly described in 1700 by Bonet. In 1856 the German physician Carl August Wunderlich made a detailed description of this condition as an acute spontaneous hemorrhagic vascular disorder of the kidney, with the presence of a hematoma dissecting the subcapsular and perirenal spaces and named it as "spontaneous apoplexy of the renal capsule". In 1910 Coenen described 13 cases. ⁽²⁾

In 2002, Zhang et al. reported the etiology of spontaneous renal hemorrhage in a meta-analysis of 47 publications in which they collected 165 cases. In 61 % the etiology was neoplastic, 48 (31 %) patients had angiomyolipoma, renal cell carcinoma was found in 43 (30 %), renal vascular diseases in 28 (17 %) and other diverse causes such as: infections, periarteritis nodosa, use of anticoagulants or antiplatelet agents in 15 % and in 7 % of the cases studied the etiology was idiopathic. Murad reported that angiolipomas larger than 4 cm have a 25 % chance of presenting as Wunderlich syndrome. ⁽²⁾

The literature reports 300 cases worldwide, most of which are reports of isolated cases diagnosed by urologists; rarely by emergency services, almost always they are patients treated for malignant neoplasms of renal cells that are complicated or debut as a non-traumatic spontaneous renal

http://revcimeq.sld.cu/index.php/imq revinmedquir@infomed.sld.cu





hemorrhage. The presence of hemoperitoneum is exceptional because the hemorrhage is limited by the resistance of the perirenal tissue. ⁽²⁾

Two articles have been published in Cuba presenting three cases of this pathology, both related to tumoral causes. ^(3, 4) The aim of this paper is to present a case of Wunderlich syndrome associated with the use of oral anticoagulants.

CLINICAL CASE

77-year-old male patient with a history of high blood pressure, ischemic heart disease, and atrial fibrillation treated with warfarin (without regular INR monitoring). He came to the emergency room with a crampy right lower back pain that had been developing for two days and was radiating to the flank, iliac fossa, and right hemiscrotum, associated with total light red hematuria without clots, nausea, sweating, chills (without fever), asthenia, and general malaise. He denied a history of trauma or other urinary symptoms. He was admitted to the Internal Medicine emergency service and the following tests were performed:

Leukogram: 12, 9 x 109/L Neutrophils: 75, 6 Hb: 11, 9 g/dl Hematocrit: 34, 9 % Platelets: 179 x 109/L INR: 8 Blood glucose: 14, 2 mmol/L

Abdominal ultrasound (Figure 1): enlarged, heterogeneous right kidney with increased echogenicity of its parenchyma. A poorly defined, heterogeneous hypoechoic image is observed towards the middle part, which appears to be related to the 3.0 cm dilated renal pelvis, with dense content inside, without visible cause.

http://revcimeq.sld.cu/index.php/imq revinmedquir@infomed.sld.cu





R17

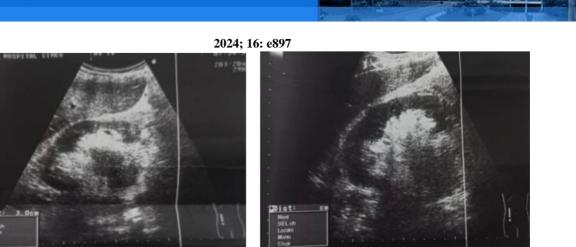

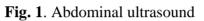

Given the suspicion of renal colic of obstructive cause, the decision was made to consult the Urology department. The physical examination revealed: fascia and gait of a sick, sweaty patient; hypocolored skin and mucous membranes, heart rate: 77 bpm; BP: 100/60 mm/Hg; FR: 23 bpm S02: 96 %.

His abdomen presented visible volume increase in the right flank, iliac fossa and lumbar fossa region, with pain on palpation of these areas and a hematoma of approximately 4 cm in diameter in the right flank region, with a purplish-greenish color (although the patient denied a history of trauma at that level). Figure 2

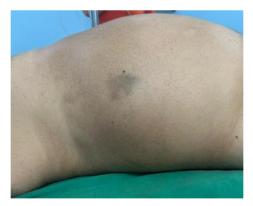

Fig. 2. Hematoma in the right flank region. Grey Turner sign

A simple CT scan of the abdomen was performed, which showed a retroperitoneal hematoma in relation to the lower pole of the left kidney and hypodense images in the renal pelvis that seemed to be related to the hematoma, and at that level they described a secondary level of

http://revcimeq.sld.cu/index.php/imq revinmedquir@infomed.sld.cu







erythrocyte sedimentation with variable density around 21 HU. Thickening of the perirenal peritoneum and a small pleural effusion on that side were also observed. Figure 3

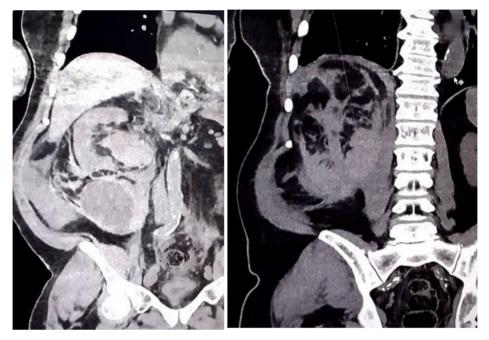

Fig. 3. Computed axial tomography of the abdomen, coronal section

The patient was admitted with a diagnosis of retroperitoneal hematoma and suspected Wunderlich syndrome. Conservative treatment was initially indicated:

- Absolute rest.
- Hydration and transfusion of fresh plasma.
- Administration of vitamin K and antibiotics.

Despite having them prescribed, during the night the patient did not take his antihypertensive medications and presented BP figures of 170/100 mmHg, with deterioration of the general condition, which motivated the change in therapeutic behavior.

The following preoperative tests were performed urgently: hemoglobin 5 g/dl; hematocrit: 15 %, INR: 5. The patient's INR was stabilized and a radical right nephrectomy was performed by laparotomy. Figure 4

http://revcimeq.sld.cu/index.php/imq revinmedquir@infomed.sld.cu





During surgery, a retroperitoneal hematoma was found in close relation to the lower pole of the right kidney, the latter being enlarged. Approximately 3500 ml of blood was aspirated and the organ was removed. Compromise of the perirenal fat and the excretory system was evident. Hemostasis was performed and the organ was closed in layers.

The histological study did not corroborate tumor, or another anatomical cause of spontaneous rupture, so it was concluded that it was Wunderlich syndrome, related to warfarin without adequate control.

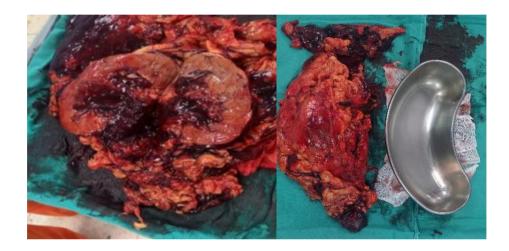

Fig. 4. Kidney removed

The patient had a six-day stay in the intensive care unit, it was necessary to improve therenal function and ventilatory mechanics (he had a medium-sized right pleural effusion). 1000 ml of red blood cells and 500 ml of plasma were transfused to replace the lost volume, and the hemoglobin level was raised to 10 g/dl.

Thenor being transferred to the operating room, he presented septicemia as a postoperative complication and required antibiotic treatment, with favorable evolution. He was discharged after 22 days, with follow-up by outpatient clinic.

http://revcimeq.sld.cu/index.php/imq revinmedquir@infomed.sld.cu





2024; 16: e897 COMMENTS

The spontaneous perirenal or subcapsular renal hemorrhage of non-traumatic cause (Wunderlich syndrome) is defined as a rare but potentially fatal condition. Approximately 300 cases are reported in the literature consulted. In Cuba, the authors found two publications of cases associated with this disease. ^(3, 4)

The origin is varied, 50 % of cases present as a tumoral disease (adenocarcinoma followed by angiomyolipoma). Other less frequent causes are: hydronephrosis, blood dyscrasias, treatment with anticoagulants, systemic diseases or rupture of renal cysts. ⁽⁵⁾

In the patient who presented, there was no evidence of any other risk factor for the disease, except for the uncontrolled use of oral anticoagulants, since the patient presented with an open INR due to the continued use of warfarin. The anatomopathological study confirmed that there was no anatomical cause, so it was concluded that it was a spontaneous retroperitoneal hematoma (Wunderlich syndrome) associated with the use of oral anticoagulants. This entity has an incidence of approximately 15 % of the total reported cases.

In clinical practice, Wunderlich syndrome can present in various forms: from nonspecific low back pain to acute surgical abdomen. Lenk's triad is present in only 20 % of cases and includes intense lumbar or flank pain, hypovolemic shock and palpable retroperitoneal tumor. ⁽⁶⁾

Diagnosis can be difficult and is based on clinical signs and symptoms, additional examinations (ultrasound, computed axial tomography and arteriography). The imaging technique that best helps to define the diagnosis and etiology of this syndrome is computed axial tomography. ⁽⁷⁾

Therapeutic options are surgery or therapeutic embolization; however, in cases where no signs of malignancy are detected on CT scan, nor active bleeding on arteriography, conservative treatment with follow-up and imaging tests every three months may be indicated. ⁽⁷⁾

It is suggested that the initial treatment in cases of retroperitoneal hematoma be conservative whenever the patient's condition allows it, but it has been shown that in the case of hemodynamic instability, surgical treatment becomes the fundamental pillar and radical nephrectomy is performed. $^{(1, 2)}$

http://revcimeq.sld.cu/index.php/imq revinmedquir@infomed.sld.cu





Nephrectomy can be performed through a laparotomy incision, especially in those patients who maintain hemodynamic instability or who present a decrease in hemoglobin and hematocrit levels in a short period of time. In recent decades, with the development of minimally invasive techniques, other ways have been incorporated for performing the procedure, such as laparoscopic nephrectomy and robot-assisted nephrectomy, with the disadvantage that well-trained personnel are needed in these procedures, as well as the instruments to perform them. ⁽⁴⁾ In untreated cases, mortality is 100 %, especially when surgical treatment is not performed; while in patients who undergo surgery, mortality is reduced to 40-50 %. ⁽³⁾

Conservative treatment should be the initial approach in these cases, provided the patient's hemodynamic status allows it. Otherwise, surgical treatment is required, which almost always consists of performing radical nephrectomy.

BIBLIOGRAPHIC REFERENCES

1. Sales R, Villa V, Caball é J, Mas A, Valencoso O, Ball ús L, et al. S ndrome de Wünderlich. Hemorragia renal espontánea. Cir Esp [Internet]. 2000 [access: 11/08/2024]; 68 (5): 493-5. Available from: <u>http://www.elsevier.es/es-revista-cirugia-espanola-36-articulo-sindrome-</u> wunderlich-hemorragia-renal-espontanea-13859

 Segura Gort árez A, Barreda Pesqueira A, Segura Gort árez A, Barreda Pesqueira A. S ńdrome de Wünderlich (hemorragia renal espont ánea). Reporte de un caso. Rev Fac Med M éxico [Internet]. 2021 [access: 11/08/2024]; 64 (6): 26-31. Available from: <u>http://www.scielo.org.mx/scielo.php?script=sci_abstract&pid=S0026-</u> 17422021000600026&lng=es&nrm=iso&tlng=es

3. P érez RP, Marichal FF, Molina EM, Pel éz RP, Rodr guez CG, Barroso MO. Enfermedad de Wunderlich: comunicación de dos casos. Arch M éd Camag üey [Internet]. 2000 [access: 11/08/2024]; 4 (4). Available from: <u>https://revistaamc.sld.cu/index.php/amc/article/view/3602</u>

http://revcimeq.sld.cu/index.php/imq revinmedquir@infomed.sld.cu





4. Pastoriza RR, Gómez JLA, Mart nez GRC. Rotura espont ánea renal o S ndrome de Wünderlich. Rev Cuba Urol [Internet]. 2017 [access: 11/08/2024]; 6 (2): 121-6. Available from: https://revurologia.sld.cu/index.php/rcu/article/view/304

5. Sánchez-Turati JG, Merayo-Chalico CE, Hernández-Castellanos VA, Saavedra Briones DV, Adrade Platas JD, Fernández Carreño AJ, et al. Síndrome de Wünderlich causado por angiomiolipoma renal de pequeñas dimensiones. Rev Mex Urol [Internet]. 2009 [access: 11/08/2024]; 69 (2): 75-8. Available from: <u>http://www.elsevier.es/es-</u> <u>revista-revista-</u> <u>mexicana-urologia-302-articulo-sindrome-wunderlich-causado-por-</u> angiomiolipoma-X2007408509495415

6. Wünderlich syndrome: a case report. An Sist Sanit Navar [Internet]. 2021 [access: 11/08/2024]; 44 (2): 311-3. Available from: https://recyt.fecyt.es/index.php/ASSN/article/view/86677/66205

7. Rey JR, Garc á SL, Freire FD, Rodrigo AA, Iglesias BR, Calvo AO. S índrome de Wünderlich: importancia del diagnóstico por imagen. Actas Urol Esp [Internet]. 2009 [access: 11/08/2024]; 33 (8): 917-9. Available from:

https://www.sciencedirect.com/science/article/pii/S0210480609728827

Conflicts of interest

The authors report no conflicts of interest.

http://revcimeq.sld.cu/index.php/imq revinmedquir@infomed.sld.cu

